Acute Severe Mitral Regurgitation Secondary to Haemophilus parainfluenzae Infective Endocarditis

Authors:	*Brian P. Kelley, ¹ Nathaniel C. Warner, ² Sanjay Venkatesh, ³ Thelsa T. Weickert ³				
	 Department of Internal Medicine, University of North Carolina Hospitals, Chapel Hill, North Carolina, USA Division of Infectious Disease, University of North Carolina Hospitals, Chapel Hill, North Carolina, USA Division of Cardiology, University of North Carolina Hospitals, Chapel Hill, North Carolina, USA *Correspondence to brian.kelley@unchealth.unc.edu 				
Disclosure:	The authors have declared no conflicts of interest.				
Received:	10.06.20				
Accepted:	17.08.20				
Keywords:	<i>Haemophilus parainfluenzae</i> , infective endocarditis (IE), native mitral valve, mitral regurgitation (MR).				
Citation:	EMJ Cardiol. 2020;8[1]:92-96.				

Abstract

Haemophilus parainfluenzae is an exceedingly rare cause of infective endocarditis, with only a few case reports describing its potential invasiveness. This case reports on a 25-year-old female who was admitted with a fever and was subsequently found to have *H. parainfluenzae* endocarditis. She was managed with intravenous antibiotics and mitral valve replacement.

INTRODUCTION

Haemophilus parainfluenzae has established itself as an important, albeit uncommon, cause of infective endocarditis (IE). In a multinational cohort study conducted in 2013 on patients hospitalised with definite or possible infective endocarditis, only 1.4% of cases were caused by a Haemophilus species, Aggregatibacter species, Cardiobacterium hominis, Eikenella corrodens, or Kingella species (the HACEK group of bacteria).¹

Historically, *H. parainfluenzae* endocarditis has been characterised as having a subacute course and usually inflicts disease in those with poor dentition and a history of pre-existing valve disease.² However, after reviewing the literature, a different tale of its pathogenicity has unfolded over the years; it can lead to an invasive disease with a mortality ranging from 10–35% in patients without any apparent risk factors.^{3,4} Reports of large, destructive vegetations that most often affect the mitral valve have been described.³ Additionally, they are frequently complicated by embolic phenomena such as cerebral emboli and splenic infarcts.⁴

The authors present the case of a 25-year-old female with no relevant medical history who was admitted for fever and was found to have acute native valve endocarditis secondary to *H. parainfluenzae*. She underwent successful replacement of the mitral valve. To the best of the authors' knowledge, this is one of the few cases demonstrating *H. parainfluenzae* endocarditis manifesting as acute severe mitral regurgitation (MR).^{3,4}

CASE PRESENTATION

A previously healthy 25-year-old female was evaluated in the University of North Carolina Hospitals Emergency Department, Chapel Hill, North Carolina, USA. She presented with 1 week of fever, headache, and neck stiffness; she described the headache as "excruciating." Additional symptoms included nausea, anorexia, and an intermittent aching sensation across her precordium that worsened on inspiration. She denied having any rashes, lower extremity swelling, or dyspnoea, and she was without additional gastrointestinal or genitourinary complaints.

The patient had no past medical history. She was up to date on her immunisation schedule and denied intravenous drug use. She also denied recent dental procedures or having come into contact with anyone sick, but did have an 8-year-old son. However, she had not been living with him prior to the onset of her symptoms. She denied any recent travel and had been practicing social distancing as part of the recommended guidelines for the coronavirus disease 2019 (COVID-19) pandemic.

On physical examination, her temperature was 39.4 °C; blood pressure: 94/64 mm Hg; heart rate: 163 beats per minute; and oxygen saturation: 94% while breathing ambient air. A physical exam was notable for photophobia, meningismus, and a hyperdynamic precordium with a 3/6 holosystolic murmur, loudest at the apex, radiating to the axilla. There were no embolic phenomena or focal neurologic deficits. Examination of the oropharynx and skin, including the palms, soles, and nails, were normal.

The blood level of haemoglobin was 11.2 g/dL; white-cell count: 5.8 x10⁹/L (reference range: 4.0-10.0 x10⁹/L) with lymphopenia; platelet count: 74,000/mm³; troponin: 0.062 ng/mL; pro-brain natriuretic peptide: 2490 pg/mL; C-reactive protein: 328.7 mg/dL; venous lactate: 2.6 mmol/L; sodium: 133 mmol/L, potassium: 3.4 mmol/L; chloride: 95 mmol/L; bicarbonate: 22 mmol/L; urea nitrogen: 14 mg/dL; creatinine: 0.64 mg/dL; glucose: 112 mg/dL; total protein: 5.8 g/dL; albumin: 3.1 g/dL; total bilirubin: 0.8 mg/dL; aspartate aminotransferase: 30 U/L; alanine aminotransferase: 36 U/L; and alkaline phosphatase: 183 U/L.

acute respiratory syndrome Severe coronavirus-2 (SARS-CoV-2) PCR testing was negative, in addition to a respiratory pathogen panel and HIV screening. CT and MRI of the brain were both unremarkable. A lumbar puncture revealed a mild neutrophilic pleocytosis with 39 nucleated cells/mm³; 75% neutrophils; 2 red blood cell count/mm³; protein: 41 mg/dL; and glucose: 58 mg/dL. The opening pressure was 17 cm H₂O. Electrocardiography showed sinus tachycardia with normal intervals and no evidence of ST segment changes. A chest X-ray showed clear lung fields.

Given her neurologic complaints and elevated cardiac biomarkers, the patient was admitted to the hospital with a working diagnosis of viral aseptic meningitis with myocarditis. Volume rescucitation was administered, in addition to empiric antimicrobial coverage with intravenous vancomycin, cefepime, and acyclovir. Upon examination, the cardiac murmur could not be reconciled with the working diagnosis and the patient denied a previous history of a cardiac murmur. Therefore, a transthoracic echocardiogram was performed, which revealed moderate MR with possible mitral valve vegetation.

Later that night, both of the peripheral blood cultures collected on admission became positive; they were reported as gram-negative rods in the electronic medical record, but re-review of the gram stain revealed them to be coccobacillary organisms in chains gram-negative and clusters, suspicious for Haemophilus spp. The following day, the blood cultures speciated H. parainfluenzae using the BD Bactec™ (Becton, Dickinson, and Company, Franklin Lakes, New Jersey, USA) continuous blood monitoring system. culture Her antibiotic regimen was subsequently narrowed to monotherapy. No susceptibility ceftriaxone testing was performed.

Two days later, the patient developed respiratory distress and her cardiac murmur dynamically changed. On auscultation, there was a harsh holosystolic murmur heard at the apex with radiation to the left lower sternal border and axilla. A repeat transthoracic echocardiogram showed severe MR and a likely perforation of the anterior (A_3) versus posterior (P_3) leaflet (Figure 1).

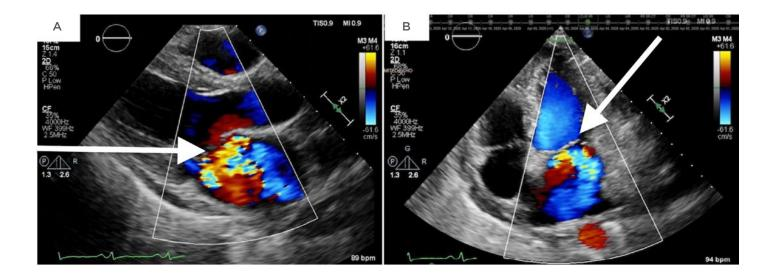

Figure 1: A repeat transthoracic echocardiogram revealing severe mitral regurgitation in the parasternal long-axis view (A) and an apical four-chamber view (B).

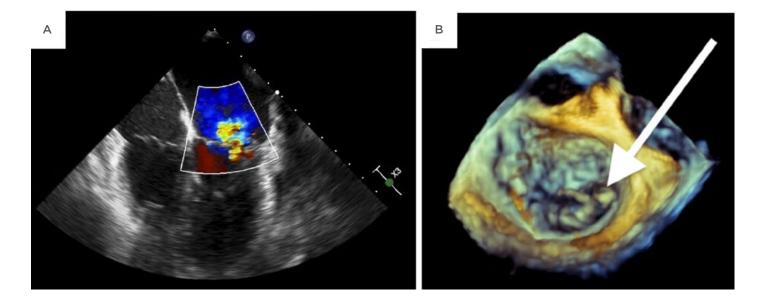

Figure 2: An intraoperative transesophageal echocardiogram demonstrating mitral regurgitation on midesophageal four-chamber view (A) as well as a 3-dimensional transthoracic echocardiogram showing a flail posterior leaflet (B).

Cardiothoracic surgery considered. was Although transesophageal echocardiography was desired for further surgical planning, it was ultimately not pursued because of the risk of periprocedural haemodynamic collapse. She was moved to the cardiac intensive care unit for closer monitoring until she underwent valve replacement. Although her presenting symptoms had mostly resolved, she continued to have sinus tachycardia with intermittent episodes of headache and fever leading up to the date of surgery.

Intraoperative findings included a perforated A_2 leaflet, a flail P_1 leaflet, and vegetations involving P_1 , P_3 , and the annulus (Figure 2). The involved leaflets, subvalvular apparatus, annulus, and a portion of the ventricle were resected and replaced with a mechanical mitral valve. The majority of its chordae tendineae were retained.

Although bacterial, fungal, and acid-fast bacilli cultures of the surgical specimens were negative, 16S rRNA sequencing of the valvular tissue revealed *H. parainfluenzae*. Repeat blood

cultures throughout the rest of her admission remained negative. The patient was started on warfarin with a goal international normalised ratio of 2.5-3.5. She completed 4 weeks of intravenous ceftriaxone with an adjunctive 10 days of gentamicin (5 days) followed by levofloxacin (5 days). Her post-discharge course was complicated by postoperative pericarditis treated with colchicine and transient neutropenia in the last week of ceftriaxone which recovered after completion of therapy.

DISCUSSION

The patient presented with multiple systemic complaints, namely fever, which is seen in 80% of cases of IE.⁵ Her symptoms of headache, meningismus, and fever led the authors to initially consider meningitis. The prominent murmur and elevated cardiac biomarkers, in combination with echocardiography and blood cultures, were the clues that she did not fit the working diagnosis of aseptic meningitis and ultimately led to the correct diagnosis of IE secondary to *H. parainfluenzae*. However, it should be noted that meningitis can occur as a complication in 3.5% of IE cases.⁶ The patient was successfully

managed with surgical replacement of the mitral valve and intravenous antibiotics. Although not recommended under current American Heart Association (AHA) guidelines, the infectious disease consultants recommended adjunctive therapy with gentamicin and levofloxacin while awaiting clinical improvement.

In addition to the nonspecific symptomatology on presentation, this case was made additionally challenging given the absence of risk factors in the patient. Interestingly, there have been several similar case reports over recent years (Table 1). Faure et al.⁷ describe a young healthy female who presented with fevers, headache, and meningismus.⁷ She was also eventually diagnosed with H. parainfluenzae endocarditis and underwent mitral valve repair. This report was helpful because the patient's initial course was very unclear and was made urgent by the severity of her illness. As in this case, careful physical examination and serial echocardiograms were required to demonstrate the presence of IE secondary to H. parainfluenzae and the progression of the mitral valvulopathy.

Table 1: Comparison of three patients with Haemophilus parainfluenzae endocarditis.

Age/sex	Location	Relevant laboratory tests	Echocardiography	Head imaging	Treatment
25-year-old female¶	Chapel Hill, North Carolina, USA	Thrombocytopenia Normal white blood cells Elevated CRP	Mitral valve vegetation with perforation	Unrevealing	Mitral valve replacement 4-week course of IV ceftriaxone
33-year-old female ⁷	Lille, France	Thrombocytopenia Leukopenia Elevated CRP	Mitral valve vegetation	Unrevealing	Mitral valve repair 6-week course of IV ceftriaxone, rifampicin, and ciprofloxacin
27-year-old male ⁹	Brooklyn, New York, USA	Thrombocytopenia Leukocytosis Elevated CRP	Mitral valve vegetation with perforation	Cerebral emboli Maxillary sinusitis	Mitral valve repair 6-week course of IV ceftriaxone

All three patients presented with acute onset of fever, chills, and myalgias.

[¶]The authors' case.

CRP: C-reactive protein; IV: intravenous.

H. parainfluenzae, a gram-negative coccobacillus, is part of the normal flora of the oropharynx. Though rare, it is a member of the HACEK group of bacteria, which are known to cause endocarditis in approximately 3% of cases.⁸ Because of their oropharyngeal affiliation, HACEK endocarditis has been associated with risk factors such as dental work and nasopharyngeal infections.9 The literature describing Н. parainfluenzae endocarditis is sparse, but there are two reviews of H. parainfluenzae endocarditis that describe it as having a subacute onset (<2 months) and a predominance in young people, with a median age of onset of 27 years. Over half of the affected patients had no underlying valvular disease, the mitral valve was most commonly affected, and no portal of entry was identified in 80% of cases. 3,4,7-10

H. parainfluenzae endocarditis has been associated with severe complications, including cerebral emboli and mitral valve perforation.⁶ Given this pathogen's propensity to embolise, close attention should be paid to any new neurologic symptoms with a low threshold for neuroimaging to evaluate for a microbial aneurysm or embolism. Although no embolic phenomena were evident on imaging, this case supports its potential for leading to severe destruction of the valvular apparatus. Clinicians should pay particular attention to any new symptoms or dynamic changes to a patient's cardiac exams as this may indicate deterioration clinical and should prompt urgent echocardiography, as well as the early involvement of cardiothoracic surgery. Intraoperatively, the patient was found to have significant deterioration of the mitral valve which necessitated resection of most of the leaflets. There was also erosion into the annulus and ventricle requiring debridement.

CONCLUSION

This case describes a young female with no previous valvular heart disease who presented with aseptic meningitis and a dynamic murmur on cardiac exam who was ultimately found to have native mitral valve endocarditis as a result of *H. parainfluenzae*. Her course was complicated by acute severe MR requiring mechanical valve replacement. The extensive destruction of the patient's valve highlights the pathogen's virulence. *H. parainfluenzae* endocarditis remains an elusive disease entitity, and though rare, in the setting of culture-negative meningitis with new valvular dysfunction, the diagnosis should be considered by obtaining blood cultures and urgent echocardiography.

References

- Chambers ST et al. HACEK infective endocarditis: characteristics and outcomes from a large, multi-national cohort. PLoS One. 2013;8(5):e63181.
- Jensek JG et al. Haemophilus parainfluenzae endocarditis. Am J Med. 1979;66(1):51-7.
- Christou L et al. Acute Haemophilus parainfluenzae endocarditis: a case report. J Med Case Rep. 2009;3:7494.
- 4. Maleka M et al. Acute *Haemophilus parainfluenzae* infective endocarditis. Ann Clin Case Rep. 2019;4:1679.

- 5. Cahill TJ, Prendergast BD. Infective endocarditis. Lancet. 2016;387(10021):882.
- Alkan G et al. Tricuspid valve infective endocarditis associated with aseptic meningitis: a rare presentation in a child. Arch Ar-gent Pediatr. 2020;118(1):e22-5.
- 7. Faure E et al. *Haemophilus* parainfluenzae endocarditis in young adults. J Med Mal. 2016;47(1):58-60.
- 8. Baddour LM et al. Infective endocarditis in adults: diagnosis,

antimicro-bial therapy, and management of complications. Circulation. 2015;132(15):1435-86.

- 9. Duzenli AE et al. *Haemophilus parainfluenzae* endocarditis associated with maxillary sinusitis and complicated by cerebral emboli in a young man. J Investig Med High Impact Case Rep. 2017;5(2):1-3.
- Bridwell RE et al. Multisystem organ failure secondary to *Haemophilus parainfluenzae* infective endocarditis on an ICD lead: a case report. Am J Emerg Med. 2019;37(8):1602.