D-chiro-inositol, Vitamin D, and Epigallocatechin Gallate Avoid Surgery in Females with Uterine Fibroids: Two Case Reports

Authors:	*Mario Montanino Oliva ^{1,2}	
	 In vitro Fertilisation (IVF) Unit, Altamedica, Rome, Italy UniCamillus - Saint Camillus International University of Health Sciences, Rome, Italy *Correspondence to mario.montanino@artemisia.it 	
Disclosure:	The author has declared no conflicts of interest.	
Received:	03.11.20	
Accepted:	15.02.21	
Keywords:	Assisted reproductive technology (ART), D-chiro-inositol (DCI), epigallocatechin gallate (EGCG), leiomyoma, myoma, uterine fibroids, vitamin D.	
Citation:	EMJ Repro Health. 2021;9[1]:95-101.	

Abstract

Uterine fibroids (UF) represent the most common benign tumours in females of reproductive age, and can negatively affect fertility. Patients with UFs need to reduce the tumour size with pharmacological treatments or surgically remove the fibroid before using assisted reproductive technology (ART). On the other hand, surgery implies long waiting times before ART to avoid the risk of rupture of the uterus. Long waiting periods are often unacceptable for older individuals who want to undergo ART procedures. Unfortunately, no specific and safe treatment for UFs is currently available. Here the author reports two cases of patients with UFs and associated heavy menstrual bleeding who seek pregnancy through ART. Both underwent a daily treatment with epigallocatechin gallate, vitamin D, vitamin B6, and D-chiro-inositol for 3 months. The patients showed a volume reduction of 73.8% and 68.4%, respectively. This was associated with decreased blood loss (42.1% and 48.7%, respectively). After 3 months from the end of the treatment, both patients underwent ART procedure without the need for surgical intervention.

INTRODUCTION

Uterine fibroids (UFs), also known as leiomyomas or myomas, are gynaecological tumours typical of reproductive age.¹ They rarely appear before menarche and usually regress after menopause.² Symptoms are present in approximately 50% of patients and mainly include heavy menstrual bleeding, which could lead to anaemia in some cases. Other symptoms depend on the volume and position of the tumour and comprise dyspareunia, pelvic pain associated with a feeling of pressure in the abdominal cavity, constipation, and urinary incontinence. The International Federation of Gynecology and Obstetrics (FIGO) classified UFs based on their location in the uterus: submucosal, pedunculate submucosal, intramural, subserosal, and five other intermediate categories. Submucosal UFs negatively affect fertility as well as intramural UFs when above 4 cm, even without cavity distortion. On the other hand, subserosal UFs have little or no effect on fertility.³

Today, the management of fibroids in those wishing to conceive is primarily surgical. However, surgery may cause pelvic and intrauterine adhesions, damaging uterine integrity. For this reason, waiting 6-12 months post-surgery is generally suggested in view of using assisted reproductive technology (ART). Such delay may represent an obstacle for elderly people approaching ART, decreasing their chances to achieve and sustain pregnancy. Hence, surgical removal of fibroids for infertility must be undertaken only when there is evidence to support the improvement in pregnancy outcomes.⁴

Pharmacological treatments are meant to reduce the symptoms and the tumour size in preparation for surgery or, possibly, to avoid the procedure altogether. They include progestogens, androgens, aromatase inhibitors, oestrogen receptor antagonists, selective progesterone receptor modulators, and gonadotropin-releasing hormone agonists.⁵ While many of these are used off-label, ulipristal acetate is the only selective progesterone receptor modulator with a specific indication for the treatment of UFs.⁶ However, ulipristal acetate was withdrawn from the market in September 2020 because of severe side effects, including liver failure.6,7

Recently, vitamin D and epigallocatechin gallate (EGCG) have shown promising results against UFs both in vitro and in vivo.^{8,9} Vitamin D deficiency has been correlated with higher risk of UF development as well as with higher UF volumes.¹⁰ Moreover, vitamin D has shown efficacy in inhibiting UF growth and in improving patients' quality of life.9 EGCG is the most abundant and biologically active catechin from green tea, accounting for at least 50% of the total catechin content in green tea leaves.¹¹ Several *in vitro*, *in vivo*, and clinical studies have shown multiple EGCG anti-cancer activities, including anti-proliferative, pro-apoptotic, antiangiogenic, and anti-invasive functions.¹² EGCG has shown the same activities on UFs, leading to tumour volume reduction and an improvement in the quality of life.8

UFs originate from the uterine smooth muscle tissue (myometrium), and their growth depends on oestrogen and progesterone.^{13,14} Worthy of note, the aromatase enzyme is over-expressed in UF tissue, allowing for autocrine production of oestradiol that facilitates tumour growth.¹³

D-chiro-inositol (DCI) is a cyclic polyalcohol belonging to the inositol family. Inositols are present in nine different stereoisomers, of which myo-inositol (MI) is the main abundant in nature, directly followed by DCI.¹⁵ Inositol is the precursor of inositol triphosphate, which acts as second messenger in all the pathways involving G-protein-coupled receptors such as insulin, follicular stimulating hormone, and thyroid-stimulating hormone.¹⁶ MI and DCI result effectively in the management of hormonal and metabolic alteration of polycystic ovary syndrome thanks to their activity as insulin second messengers.¹⁷ Despite their similar molecular shape, they play different roles even when involved in the same pathways. Indeed, these two molecules act as insulin second messengers: MI driving the intracellular glucose intake while DCI stimulates glycogen synthesis. For this reason, their ratio is specific and regulated for each organ and tissue.¹⁸ Recently, DCI showed efficacy in downregulating, in a dose-dependent manner, the mRNA expression of the aromatase enzyme in granulosa cells.¹⁹ This effect prompted the investigation of DCI applications in oestrogendependent pathologies, including UFs.

Here the authours report two cases of females with UF treated with DCI, vitamin D, and EGCG, in order to define a novel and safe nonpharmacological treatment to avoid surgery before ART.

CASE DESCRIPTION

Two females with UF, Case 1 and Case 2, were recruited between March and September 2020 and gave their oral informed consent after the explanation of the study purpose. This study was conducted following the Ethical Principles of the Helsinki Declaration and the national laws. Both patients were seeking pregnancy through ART.

The patients underwent a treatment consisting of 150 mg epigallocatechin gallate, 1,000 IU vitamin D, 5 mg vitamin B6, and 50 mg DCI (Delphys[®] plus, Farmares Srl, Rome, Italy) once per day for 3 months. This dosage was chosen because of the previous clinical data of the study of Porcaro et al.,²⁵ which obtained significant results in reducing UF volume and controlling symptoms in the absence of side effects. Transvaginal 2D images of the uterus were obtained both in the mid-sagittal and transverse planes by a single observer using a Voluson[™] E8 (GE Healthcare, Chicago, Illinois, USA) and a 7.5 MHz transvaginal probe. The 3D volumetric acquisitions were obtained for each UF on the mid-sagittal plane. Measurements of the fibroid in mm (anterio-posterior, longitudinal, and transverse) were recorded in ViewPoint™ (GE Healthcare). The 3D data were reviewed using SonoView Pro[®] (Medison Ltd., Seoul, South Korea) and UF volumes were calculated using virtual organ computed-aided analysis (VOCAL). The 3D volumetric measure was re-opened using SonoView Pro software and the outline of the UFs was traced manually using VOCAL, with six steps of rotation, 30° apart. After manual tracing, the VOCAL programme automatically displayed the 3D reconstructed fibroid with its volume. The patients were evaluated at baseline, after 3 months of treatment (T1), and at followup, performed after a further 3 months without any treatment (T2).

Case 1

A 38-year-old female seeking pregnancy was referred to the authors' fertility centre. The patient, with a BMI of 21.3 kg/m², reported an intense blood loss and transvaginal sonography showed an intramural UF with a volume of 164.3 cm³. The UF led to uterine cavity distortion and the patient was eligible for surgery in view of the ART procedure. The patient reported an increase in serum vitamin D content from baseline (16.3 ng/ dL) to the end of the treatment (24.1 ng/dL). The vitamin D serum level did not report a relevant variation at T2 (23.8 ng/dL). At baseline, the patient answered a standard semi-quantitative pictorial guestionnaire for the evaluation of blood loss,¹ showing an estimated blood loss of 85 mL. Although the heavy bleeding reduced red blood cell (RBC) count, with a value of 3.8 millions/ mm³, the patient showed a normal haemoglobin (Hb) level (12.61 g/dL). At T1, a 70.96% reduction of UF volume was observed (47.7 cm³), accompanied by a 42.1% reduction of bleeding (50 mL). Despite the blood loss reduction, RBC and Hb did not show notable improvement, with respective values of 3.8 millions/mm³ and 12.80 g/dL. At T2, the patient underwent further evaluation after 3 months without any treatment. The results indicated a modest volume and bleeding increase, compared to T1 (21.54% and 10.00%, respectively). Volume reduction and

blood loss are reported in Figure 1 and Figure 2, respectively. On the other hand, the RBC count increased to 12.81 g/dL, while the haemoglobin remained unchanged (12.72 g/dL). These results are reported in Table 1. After the study period, the patient did not need surgical intervention before ART.

Case Two

A 39 year-old female seeking pregnancy was referred to the author's fertility centre. The patient, with a BMI of 23.4 kg/m², reported an intense blood loss and transvaginal sonography showed an intramural UF with a volume of 77.9 cm³. The UF led to uterine cavity distortion and the patient was eligible for surgery in view of the ART procedure. The patient reported an increase in serum vitamin D content from baseline (14.2 ng/dL) to the end of treatment (19.8 ng/dL). The vitamin D serum level did not report a relevant variation at T2 (20.1 ng/dL). At baseline, the patients answered a standard semi-quantitative pictorial questionnaire for the evaluation of blood loss,¹ showing an estimated blood loss of 92 mL. Although heavy bleeding reduced RBC with a value of 3.25 millions/mm³, the patient showed a normal haemoglobin level (11.1 g/dL). At T1, a 65.98% reduction of UF volume was observed (26.5 cm³), accompanied by a 47.8% reduction of bleeding (48 mL). Despite the blood loss reduction, RBC and Hb did not show notable improvement, with respective values of 3.75 millions/mm³ and 11.90 g/dL. At T2, the patient underwent further evaluation after 3 months without any treatment. The results indicated a modest bleeding increase despite the absence of volume increase, compared to T1 (18%). Volume reduction and blood loss are reported in Figure 1 and Figure 2, respectively. On the other hand, the RBC count increased to 11.93 g/dL while the haemoglobin remained unchanged (11.57 g/dL). The results are reported in Table 1. After the study period, the patient did not need surgical intervention before ART.

DISCUSSION

In these two cases, the combination of EGCG, vitamin D, vitamin B6, and DCI avoided surgical intervention before undergoing ART procedure. In fact, at the end of the treatment, both patients showed an important UF volume and bleeding

reduction, and surgery was no longer necessary. vitamin D and EGCG, alone and in combination, Although the period of treatment was insufficient for restoring the RBC level, a normal erythrocyte count was obtained on the second follow- D supplementation reduced the progression to up according to the erythropoietic capacity, which requires 12-16 weeks. In previous studies, conventional surgical or medical therapy.

showed promising results in the management of UFs.⁸ In the study of Ciavattini et al.,¹⁰ vitamin severe symptomatology and, thus, the need for

Table 1: Results of Case Studies 1 and 2.

	Baseline	T1	T2
Case 1			·
Volume (cm ³)	164.3	47.7	60.8
Bleeding (mL)	85	50	55
Menstrual length (days)	6.0	5.5	5.5
Vitamin D serum level (ng/dL)	16.3	24.1	23.8
RBC (millions/mm3)	3.80	3.80	12.81
Hb (g/dL)	12.61	12.80	12.72
Case 2	0	·	
Volume (cm ³)	77.9	26.5	26.5
Bleeding (mL)	92	48	57
Menstrual length (days)	7.0	5.0	5.0
Vitamin D serum level (ng/dL)	14.2	19.8	20.1
RBC (millions/mm ³)	3.25	3.75	11.90
Hb (g/dL)	11.10	11.93	11.57

RBC: red blood cell; Hb: haemoglobin; T1: after 3 months of treatment; T2: follow-up performed after further 3 months without any treatment.

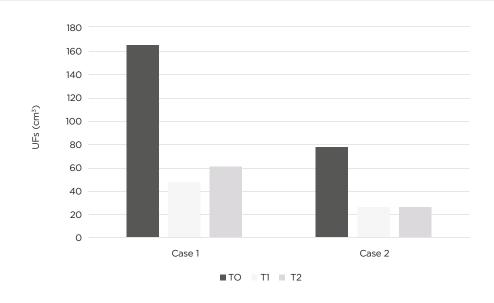

Figure 1: Uterine fibroid volume (cm³) in Case 1 and Case 2 at baseline (TO), after the end of the treatment (T1), and after 3 months of follow-up without any treatment (T2).

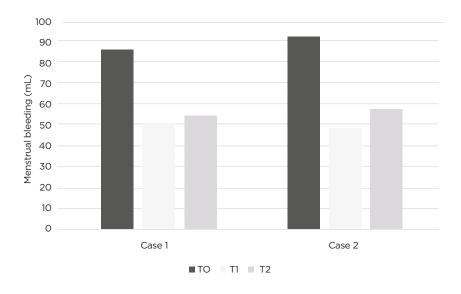

Figure 2: Menstrual bleeding (mL) in Case 1 and Case 2 at baseline (TO), after the end of the treatment (T1), and after 3 months of follow-up without any treatment (T2).

In particular, vitamin D showed significant growth inhibition compared with the control, which showed an increase in UF volume as well as worsening of the symptomatology.¹⁰ Although vitamin D did not lead to UF volume reduction in the Ciavattini et al. research, recent studies report that vitamin D can reduce UF size both *in vitro* and *in vivo* via the suppression of cell growth and proliferation-related genes.^{20,21}

In particular, vitamin D showed efficacy in inhibiting proliferation in UF cell line (human uterine leiomyoma cells) through the downregulation of proliferating cell nuclear antigen and cyclin-dependent kinase 1, a crucial protein involved in cell cycle regulation. In the same study, vitamin D demonstrated a proapoptotic effect by reducing the expression of B-cell lymphoma 2.²²

In recent years, EGCG also proved effective in the treatment of UFs.^{8,23-26} Its activity has been demonstrated both *in vitro* and *in vivo*, showing anti-proliferative and pro-apoptotic effects. Patients treated with oral EGCG reported UF volume reduction as well as improvement in symptomatology.

EGCG, like vitamin D, showed anti-proliferative and pro-apoptotic pathways through the downregulation of proliferating cell nuclear antigen, cyclin-dependent kinase 4, and B-cell lymphoma 2.²⁵⁻²⁷ These effects were also demonstrated in the nude mouse model after the inoculation of the UF cell, with a significant tumour size reduction.²⁶

In the study of Porcaro et al.,²⁴ the combination of vitamin D and EGCG has been tested for the first time in females diagnosed with UFs. The results showed UF volume reduction and improvement of the symptomatology.²⁴

The use of aromatase inhibitors the in management of UFs resulted in a significant tumour volume and symptom reduction.^{28,29} However, a recent Cochrane review stated that the evidence is insufficient to support the use of aromatase inhibitor drugs in the treatment of UFs³⁰ because of the lack of studies and the significant side effects. DCI, in combination with MI in a 40:1 ratio, enhances the signal of insulin¹⁷ in pathologies characterised by insulin resistance, such as polycystic ovary syndrome, showing high efficacy and a good safety profile. Moreover, the effect of DCI in downregulating aromatase expression¹⁹ opens to a broad spectrum of applications for different therapeutic targets, including UFs. UF cells overexpress the aromatase enzyme, producing oestradiol and sustaining their own proliferation.^{13,31} In this regard, this is the first report of the use of DCI in the management of UF before using ART. The results suggest a high efficacy in reducing UF volume and menstrual bleeding, so that surgery was no longer necessary. The activity of DCI

on the aromatase might explain the important volume reduction reported in both cases. It is possible to speculate that vitamin D and EGCG exert their anti-proliferative and pro-apoptotic effects, enhanced by the activity of DCI.

The literature reports the correlation between UFs and fertility.³ Submucosal, peduncular submucosal, and intramural UFs facing the internal uterine wall may deform the uterine cavity and alter the endometrium. As a consequence, gamete transport is impaired and the ability for embryo implantation reduced.³ Surgery should be considered in infertile patients with fibroids before using ART.³² However, surgery is associated with a 0.47% increased risk of uterine rupture in a following pregnancy in the short-term,³³ and ART

procedures should be postponed. In the cases reported, treatment with DCI, vitamin D, and EGCG avoided surgical procedures and the need for a waiting period before ART. Randomised and controlled clinical trials are required to support these preliminary findings.

CONCLUSION

In conclusion, the combination of EGCG, vitamin D, and DCI shows high efficacy in reducing UF volume and, consequently, avoids the need for surgery. Such an approach represents an effective and safe alternative to other pharmacological treatments to avoid the delay before undergoing ART procedures but also for all those patients eligible for surgical treatment.

References

- De La Cruz MS, Buchanan EM. Uterine fibroids: diagnosis and treatment. Am Fam Physician. 2017;95(2):100-7.
- Englund K et al. Sex steroid receptors in human myometrium and fibroids: changes during the menstrual cycle and gonadotropin-releasing hormone treatment. J Clin Endocrinol Metab. 1998;83(11):4092-6.
- Zepiridis LI et al. Infertility and uterine fibroids. Best Pract Res Clin Obstet Gynaecol. 2016;34:66-73.
- Carranza-Mamane B et al. The management of uterine fibroids in women with otherwise unexplained infertility. J Obstet Gynaecol Can. 2015;37(3):277-85.
- 5. Vilos GA et al. The management of uterine leiomyomas. J Obstet Gynaecol Can. 2015;37(2):157-78.
- Rabe T et al. Selective progesterone receptor modulators for the medical treatment of uterine fibroids with a focus on ulipristal acetate. Biomed Res Int. 2018;2018:1374821.
- Meunier L et al. Acute liver failure requiring transplantation caused by ulipristal acetate. Clin Res Hepatol Gastroenterol. 2020;44(3):45-9.
- Ciebiera M et al. The evolving role of natural compounds in the medical treatment of uterine fibroids. J Clin Med. 2020;9(5):1479.
- Ciebiera M et al. Vitamin D and uterine fibroids-review of the literature and novel concepts. Int J Mol Sci. 2018;19(7):2051.
- Ciavattini A et al. Hypovitaminosis D and "small burden" uterine fibroids: opportunity for a vitamin

D supplementation. Medicine (Baltimore). 2016;95(52):5698.

- Khan N et al. Targeting multiple signaling pathways by green tea polyphenol (-)-epigallocatechin-3-gallate. Cancer Res. 2006;66(5):2500-5.
- Gan RY et al. Absorption, metabolism, anti-cancer effect and molecular targets of epigallocatechin gallate (EGCG): an updated review. Crit Rev Food Sci Nutr. 2018;58(6):924-41.
- Bulun SE et al. Expression of the CYP19 gene and its product aromatase cytochrome P450 in human uterine leiomyoma tissues and cells in culture. J Clin Endocrinol Metab. 1994;78(3):736-43.
- Ishikawa H et al. Progesterone is essential for maintenance and growth of uterine leiomyoma. Endocrinology. 2010;151(6):2433-42.
- Milewska EM et al. Inositol and human reproduction. From cellular metabolism to clinical use. Gynecol Endocrinol. 2016;32(9):690-5.
- Bizzarri M et al. Pharmacodynamics and pharmacokinetics of inositol(s) in health and disease. Expert Opin Drug Metab Toxicol. 2016;12(10):1181-96.
- Genazzani AD. Inositol as putative integrative treatment for PCOS. Reprod Biomed Online. 2016;33(6):770-80.
- Gateva A et al. The use of inositol(s) isomers in the management of polycystic ovary syndrome: a comprehensive review. Gynecol Endocrinol. 2018;34(7):545-50.
- 19. Sacchi S et al. Modulation of

gonadotrophin induced steroidogenic enzymes in granulosa cells by d-chiroinositol. Reprod Biol Endocrinol. 2016;14(1):52.

- Halder SK et al. 1,25-dihydroxyvitamin D3 treatment shrinks uterine leiomyoma tumors in the Eker rat model. Biol Reprod. 2012;86(4):116.
- Halder SK et al. Paricalcitol, a vitamin D receptor activator, inhibits tumor formation in a murine model of uterine fibroids. Reprod Sci. 2014;21(9):1108-19.
- 22. Sharan C et al. Vitamin D inhibits proliferation of human uterine leiomyoma cells via catechol-Omethyltransferase. Fertil Steril. 2011;95(1):247-53.
- 23. Ciebiera M et al. Alternative oral agents in prophylaxis and therapy of uterine fibroids-an up-to-date review. Int J Mol Sci. 2017;18(12):2586.
- 24. Porcaro G et al. Vitamin D plus epigallocatechin gallate: a novel promising approach for uterine myomas. Eur Rev Med Pharmacol Sci. 2020;24(6):3344-51.
- 25. Zhang D et al. Antiproliferative and proapoptotic effects of epigallocatechin gallate on human leiomyoma cells. Fertil Steril. 2010;94(5):1887-93.
- 26. Zhang D et al. Green tea extract inhibits proliferation of uterine leiomyoma cells in vitro and in nude mice. Am J Obstet Gynecol. 2010;202(3):281-9.
- 27. Ahmed RS et al. Biological and mechanistic characterization of novel prodrugs of green tea polyphenol epigallocatechin gallate analogs in

human leiomyoma cell lines. J Cell Biochem. 2016;117(10):2357-69.

- Hilário SG et al. Action of aromatase inhibitor for treatment of uterine leiomyoma in perimenopausal patients. Fertil Steril. 2009;91(1):240-3.
- 29. Parsanezhad ME et al. A randomized, controlled clinical trial comparing the effects of aromatase inhibitor (letrozole) and gonadotropinreleasing hormone agonist (triptorelin) on uterine leiomyoma

volume and hormonal status. Fertil Steril. 2010;93(1):192-8.

- Song H et al. Aromatase inhibitors for uterine fibroids. Cochrane Database Syst Rev. 2013;(10):CD009505.
- 31. Folkerd EJ et al. Aromatase activity in uterine leiomyomata. J Steroid Biochem. 1984;20(5):1195-200.
- 32. Eldar-Geva T et al. Effect of intramural, subserosal, and submucosal uterine fibroids on the

outcome of assisted reproductive technology treatment. Fertil Steril. 1998;70(4):687-91.

 Gambacorti-Passerini Z et al.
 Trial of labor after myomectomy and uterine rupture: a systematic review. Acta Obstet Gynecol Scand.
 2016;95(7):724-34.

FOR REPRINT QUERIES PLEASE CONTACT: INFO@EMJREVIEWS.COM