

Supplementary Figure 1: Clinical photo and abdominal radiograph.



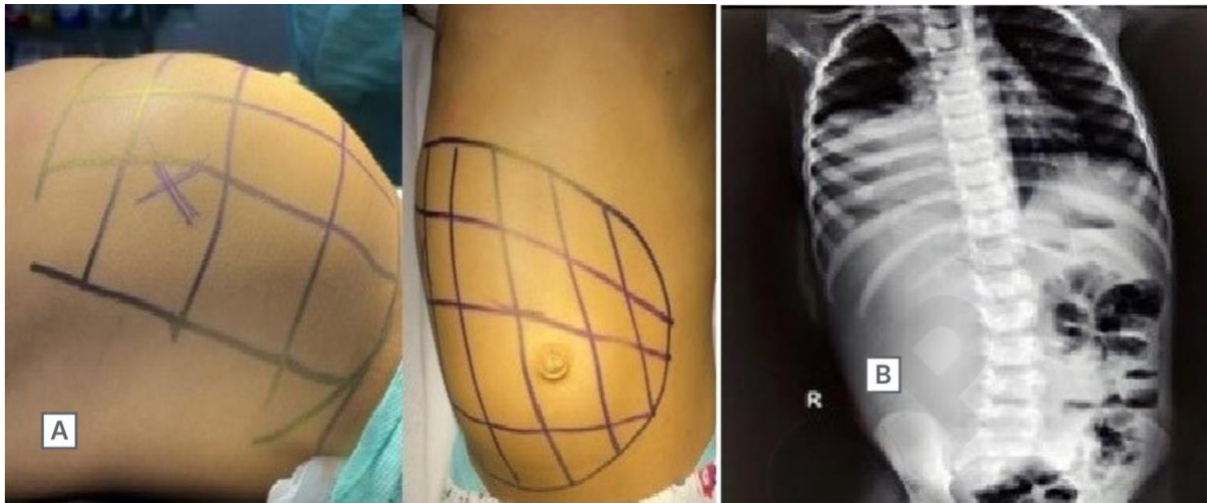

A) Clinical image showing outline of the abdominal mass on palpation, extending from the right lumbar region and crossing the midline. **B)** Abdominal radiograph showing a large, homogenous soft tissue opacity occupying the right half of the abdomen, with displacement of bowel loops to the left. There is elevation of right hemi-diaphragm with blunting of right costophrenic angle.